

Direct Laminate Veneers with Resin Composites: Two Case Reports with Five-Year Follow-ups

Yahya Orcun Zorba, MS, PhD; Yusuf Ziya Bayindir, MS, PhD; Cagatay Barutcugil, MS

Abstract

Aim: The aim of this report is to present five-year follow-ups of two different applications for the use of direct laminate resin-based composite veneers to improve esthetics.

Background: Defects in the maxillary anterior teeth, such as enamel hypoplasia and peg lateral, can present esthetic challenges. Furthermore, a treatment plan that can be completed in a single appointment is highly desirable. This case report presents two different clinical cases involving the use of direct laminate resin-based composite veneers with five-year follow-ups.

Case Report: Case 1: A 17-year-old female patient was referred for treatment of her anterior teeth, which were unesthetically altered due to enamel hypoplasia and dental caries. A treatment plan was developed that included restoring the affected teeth with direct resin-based composite laminate veneers to improve the patient's appearance. The six maxillary anterior teeth were prepared for and restored with direct resin-based composite laminate veneers. At the five-year follow-up, the patient was satisfied with the restorations both esthetically and functionally.

Case 2: A 15-year-old female patient also was referred for treatment to improve the appearance of her maxillary anterior teeth. A treatment plan was developed with two objectives: (1) to restore the undersized supernumerary crown in the area of the maxillary right lateral incisor and (2) to close the anterior diastemas. The facial surfaces were conservatively prepared and resin-based



composite was applied with the aid of transparent crown forms. After completion of the treatment, the patient was recalled at six-month intervals. At the five-year follow-up appointment, the restorations were intact, no adverse effects were noted, and the resultant appearance was highly satisfactory for the patient.

Summary: The use of direct resin-based composite laminate veneers and adhesive bonding systems has been shown to provide an esthetic alternative to metal-ceramic or all-ceramic crowns for the rehabilitation of anterior teeth. This treatment option offers another advantage, namely a lower cost compared to an indirect technique. Other more complex and costly treatment options in the future are not ruled out.

Clinical Significance: In the present two cases, the initial and five-year follow-up results support the use of direct resin-based composite laminate veneers with minimal altering of healthy tooth structure. Such results should encourage clinicians to seek a cost-effective technique such as direct resin restorations to improve a patient's esthetic appearance in a single appointment.

Keywords: Direct resin-based composites, composite restorations, enamel hypoplasia, supernumerary teeth, peg lateral, laminate veneers.

Citation: Zorba YO, Bayindir YZ, Barutcugil C. Direct Laminate Veneers with Resin Composites: Two Case Reports with Five-Year Follow-ups. J Contemp Dent Pract [Internet]. 2010 July; 11(4):056-062. Available from: http://www.thejcdp.com/journal/view/volume11-issue4-zorba

Introduction

Patients' demand for esthetic restorations and their increasing desire to preserve remaining sound tooth structure are pushing dentists to broaden the clinical indications for direct resinbased composite restorations.¹

The improvement in modern adhesive techniques, enhanced handling characteristics of resin-based composites, and preparation designs allow clinicians to use a more conservative treatment protocol involving a reliable and direct chairside protocol for the restoration of the teeth.^{2–4}

Completion of the treatment in the anterior region in a single appointment is one of the major goals of the restorative approach.

The use of laminate veneers is a conservative method of restoring the appearance of teeth that are discolored and pitted, while potentially eliminating a midline diastema. Such veneers also can provide extremely good esthetic results, yet are conservative in nature and a sound alternative to more extensive restorative procedures. A conservative veneer technique involves the application of the resin-based composites without tooth reduction. Furthermore, resin-based composite veneers can be altered and repolished *in situ*, which is very useful when

subtle changes in contour, such as alteration of the emergence profile, are desired. Also, composite resin veneers are not as expensive when compared to porcelain laminate veneers.[§]

Enamel hypoplasia is a defect in tooth enamel characterized by less enamel than normal.

Defects include small pits or dents in the tooth that are so widespread that the entire tooth is small and/or misshaped.

The absence of normal enamel morphology invariably results in severely compromised esthetics.

Treatment options depend on the severity of the enamel hypoplasia of a particular tooth and the changes associated with it. The most conservative treatment consists of bonding a tooth-colored restorative material to the affected surface to prevent or reduce sensitivity and to achieve the desired esthetic outcome.

Total Carlotterian content in the tooth enamel hypoplasia of a particular tooth and the changes associated with it. The most conservative treatment consists of bonding a tooth-colored restorative material to the affected surface to prevent or reduce sensitivity and to achieve the desired esthetic outcome.

Total Carlotterian content in the tooth is small enamely and the tooth is small enamely

On the other hand, when supernumerary teeth are present, treatment might include orthodontic and surgical intervention for both functional or esthetic reasons. Description of location and morphological type, of which there are four: conical, tuberculate, supplemental, and odontome. Treatment depends on the type and position of the supernumerary tooth and on the corresponding effects on adjacent teeth.

A peg lateral, for example, is defined as "an undersized, maxillary lateral incisor" 13 that may be associated with other dental anomalies, such as canine transposition and overretained deciduous teeth. Individuals with malformed lateral incisors often display a diastema in the midline region caused by the distal movement of the central incisor. 14 Due to their reduced size, malformed lateral incisors also may allow the formation of other diastema in the anterior region. Patients with peg lateral incisors can exhibit otherwise normal dentitions. Treatment options include porcelain laminate veneers, metal-ceramic restorations, and all-ceramic crowns, as well as minimally invasive procedures such as direct resin-based composite bonding. 15 With improvements in adhesive dentistry, a number of different materials and treatment options are available for restorative esthetic procedures.

The aim of this report is to present five-year followups of two different applications of direct laminate resin-based composite veneers to improve esthetics.

Clinical Report

Case 1

A 17-year-old female patient was referred to the Department of Restorative Dentistry at Ataturk University for evaluation and treatment of multiple carious lesions involving her anterior teeth. Prior to treatment, detailed dental, medical, and social histories were obtained.

Intraoral examination revealed enamel hypoplasia affecting the anterior teeth with dental caries in the four maxillary incisors accompanied by a midline diastema (Figure 1). The patient's periodontal status was assessed and found to be otherwise healthy and noncontributory. A treatment plan was developed with the goal of restoring the carious maxilary left and right incisors and canines and improving the patient's appearance with direct resin composite laminate veneers. The treatment plan was approved by the patient. Intraoral photographs were taken for publication.

Shade selection was performed on clean, hydrated teeth followed by removal of the dental caries using a round tungsten carbide bur (SS White Burs, Lakewood, NJ, USA) in a slow-speed handpiece. For the six maxillary anterior teeth, 0.5 mm of facial reduction was achieved using high-speed water-cooled diamond burs for direct resinbased composite laminate veneers. The cervical margin was placed 0.5 mm supragingivally. All tooth preparations were free of sharp internal line angles, and the cervical margins had chamfer finish lines.

The prepared teeth were then etched with 35 percent orthophosphoric acid: 15 seconds for dentin and 30 seconds for enamel (Vococid; Voco, Cuxhaven, Germany). The teeth were rinsed with water to remove the etching agent. One-bottle bonding agent was applied (Single Bond, 3M-ESPE, St. Paul, MN, USA) following the manufacturer's instructions. Then resinbased composite (Valux Plus; 3M-ESPE, St. Paul, MN, USA) was used in the restoration

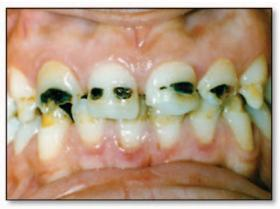

Figure 1. Case 1. Preoperative appearance of the anterior teeth.

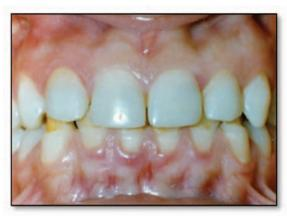

Figure 2. Case 1. Postoperative appearance of the teeth.

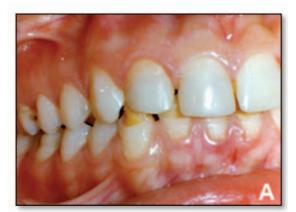

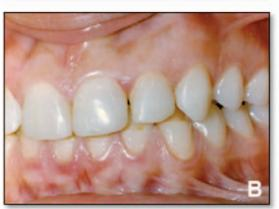

Figure 3. A and B. One-year follow-up of Case 1.

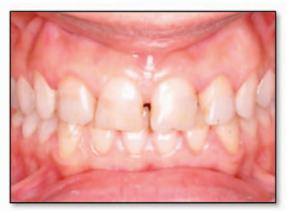

Figure 4. Case 1. Five years after treatment completion. Esthetic appearance has been improved and the composite laminate veneers are still satisfactory, although not ideal in appearance. Resin chipping led to the reappearance of the entire midline diastema.

of the patient's maxillary anterior teeth. The composite resin was visible light polymerized for 40 seconds and any residual excess at the restorative margin was removed with a series of finishing burs, followed by polishing to a high luster using aluminum oxide discs (Sof-Lex; 3M ESPE, St. Paul, MN, USA) (Figure 2). The patient was recalled approximately every six months for follow-up examinations. At the one-year followup appointment, no chipping, discoloration, or secondary caries were noted (Figure 3). During the follow-up examination pulp vitality testing was conducted using a vitalometer (Parkell Electronics Division, Farmingdale, NY, USA). The periodontal status of the restored teeth was evaluated using a gingival index (GI) by pocket probing (Hu-Friedy, Chicago, IL, USA). At the five-year follow-up visit, neither secondary caries nor marginal discoloration were detected. However, the diastema between the central incisors was evident again, apparently due to chipping of the composite resin, but it was not as wide as its original dimension (Figure 4). Despite the return of the midline diastema, the patient was quite satisfied with the composite laminate veneers both esthetically and functionally.

Case 2

A 15-year-old female patient was referred to the Department of Restorative Dentistry at Ataturk University for evaluation and possible treatment of her maxillary anterior teeth. Prior to treatment, detailed dental, medical, and social histories were obtained from the patient.

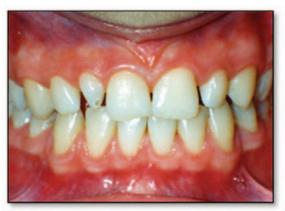

Figure 5. Appearance of teeth before treatment in Case 2.

Clinical and radiographical examinations revealed a supernumerary tooth between the maxillary right central and lateral incisors and a peg-shaped maxillary left lateral incisor (Figure 5). Different treatment plans were offered to the patient to include extraction of the supernumerary tooth and repositioning the teeth with orthodontic treatment. conversion of the supernumerary tooth to a lateral incisor, revision of the maxillary right lateral incisor to a canine, and restoring the maxillary left peg lateral incisor to normal size with a direct, resin-based composite restoration. The patient declined orthodontic treatment because of the duration of therapy and expressed a desire to retain the supernumerary tooth but have it restored with a direct resin-based composite restoration.

The spaces in the dental arch were measured prior to treatment. The shade selection was completed on clean and hydrated teeth. The facial surface was conservatively prepared in the enamel with a long, tapered diamond bur without involving dentin. A two-step total etching system was applied (Vococid; Voco, Cuxhaven, Germany, and Single Bond; 3M-ESPE, St. Paul, MN, USA) for adhesive conditioning of the enamel surface. Transparent crown forms of an appropriate size (Strip Crown Forms: 3M-ESPE, St. Paul, MN, USA) were selected and adapted to the teeth. Then composite resin (Valux Plus; 3M-ESPE, St. Paul, MN, USA) was applied using the transparent strip crown and polymerized for 40 seconds from both the labial and palatal aspects.

The restorations were contoured and polished with polishing discs (Sof-Lex; 3M ESPE, St.

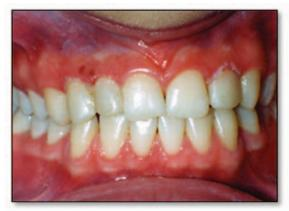

Figure 6. Case 2. Appearance of teeth after treatment.

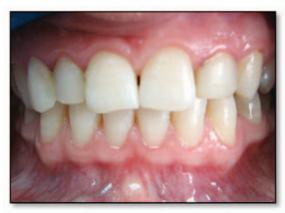

Figure 7. Case 2. One year after completion of the treatment.

Paul, MN, USA). Any necessary occlusal equilibration was accomplished with an egg-shaped bur and the final polishing was repeated. At the completion of placement (Figure 6), the importance of rigorous and effective oral hygiene was reemphasized, and the patient was recalled at six-month intervals. One-year follow-up results showed this treatment was a viable technique in esthetic enhancement of the anterior region (Figure 7).

At the five-year follow-up appointment, there were no adverse effects in the restored teeth, and the resultant appearance was highly satisfactory for the patient, who had no complaints about the restorations (Figure 8).

Discussion

Maxillary anterior malformations, such as enamel hypoplasia and peg lateral incisors can present esthetic problems. ^{16,17} Such situations also can

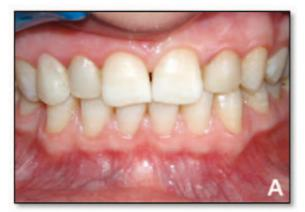

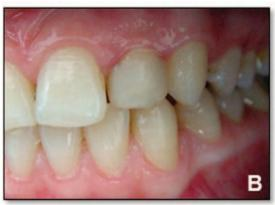

Figure 8. Case 2. Facial (A) and lateral (B) views five years after the restorations had been placed. The patient was still quite satisfied with the outcome and had no complaints about the restorations.

demand expeditious treatment from a psychosocial point of view. A great number of treatment modalities are available for the treatment of anterior teeth affected by enamel hypoplasia. However, resin-based composite restorations allow for minimally invasive preparations, or no preparation, when assuming the replacement of decayed or missing tooth structures. This thinking is part of a new concept called "bio-aesthetics," giving priority to nonrestorative or additive procedures such as bleaching, microabrasion, enamel recontouring, and direct composite resins. ²⁰

Resin-based composite laminate veneers have been extensively investigated and supported by several clinical and laboratory studies. ^{22,23,24} However, there are a few long-term follow-up studies with direct resin-based restorations. The case reports presented here depict two different clinical cases involving direct composite resin restorations with long-term follow-up (five years). Both cases resulted in satisfactory outcomes for the patient and dental team. In addition, there was

no gingival inflammation observed at the five-year recall. In both cases, a two-step, total-etch system was utilized. Although Bekes et al. 25 showed no differences between the total-etch and self-etch in Class I and II restorations, studies have shown that total-etch systems were more successful than self-etch system for enamel bonding. 26,27 In the two cases presented, no chipping was detected on the restorations in long-term follow-up, except the mesial restorations of the central incisors in Case 1.

The esthetic defects in patients with peg lateral incisors consist of both a malformed tooth and the presence of diastema between the teeth. Treatment has two primary objectives: (1) restore the undersized crown and (2) close the diastema. Esthetic enhancement of the anterior region can be accomplished using a variety of methods. In the most severe cases, porcelain veneers may be the better option. However, conservative restorative dentistry with directly applied resinbased composite restorations should be considered a primary treatment option among the conservative esthetic treatment techniques. 20,28

Summary

The use of the direct laminate veneer technique with adhesive bonding systems and composite resin materials is shown for two cases with good esthetic results. Another advantage of this type of treatment is the reduced cost compared to an indirect technique. A significant advantage of resin-based restorations, over other restorative materials, is that repairs may be possible intraorally without the risk of modifying esthetics or mechanical performance.

Clinical Significance

In the present two cases, the initial and five-year follow-up results were found to be satisfactory for both patients and the treatment team involved. Such results should encourage clinicians to seek a cost-effective technique such as direct resin-base restorations to reestablish the esthetic appearance of patients in a single appointment.

References

- Deliperi S, Bardwell DN, Congiu MD. Reconstruction of severely damaged endodontically treated and bleached teeth using a microhybrid composite resin: two-year case report. Pract Proced Aesthet Dent. 2003; 15(3):221-6.
- 2. Terry DA. Adhesive reattachment of a tooth fragment: the biological restoration. Pract Proced Aesthet Dent. 2003; 15(5):403-9.
- 3. Zorba YO, Ozcan E. Reattachment of coronal fragment using fiber-reinforced post: a case report. Eur J Dent. 2007; 1(3):174-8.
- 4. Adanir N, Ok E, Erdek Y. Re-attachment of subgingivally oblique fractured central incisor using a fiber post. Eur J Dent. 2008; 2(2): 138-41.
- 5. Bulbule NS, Motwani BK, Tunkiwala A, Pakhan AJ. Esthetic rehabilitation with laminate veneers. J Indian Prosthodont Soc 2006; 6(2):101-4.
- 6. Schmidseder J, Aesthetic dentistry. New York: Thieme; 2000. p. 125-31, 206-7.
- 7. Dunlap C. Abnormalities of teeth. 2004 Sept [cited 2010 May 22]. http://dentistry.umkc.edu/practition/assets/AbnormalitiesofTeeth.pdf.
- 8. Murray JJ, Shaw L. Classification and prevalence of enamel opacities in the human deciduous and permanent dentitions. Arch Oral Biol. 1979; 24(1):7-13.
- Williams WP, Becker LH. Amelogenesis imperfecta: functional and esthetic restoration of a severely compromised dentition. Quintessence Int. 2000; 31(6):397-403.
- 10. Li RW. Adhesive solutions: report of a case using multiple adhesive techniques in the management of enamel hypoplasia. Dent Update. 1999; 26(7):277-82, 284, 287-7.
- Garvey MT, Barry HJ, Blake M. Supernumerary teeth—an overview of classification, diagnosis and management. J Can Dent Assoc. 1999; 65(11):612-6.
- 12. Mitchell L. An introduction to orthodontics. 1st ed. Oxford: Oxford University Press, 1996.
- 13. The glossary of prosthodontic terms. J Prosthet Dent. 1999; 81(1):39-110
- Geiger A, Hirschfeld L. Minor tooth movement in general practice 3rd ed. St. Louis: Mosby; 1974.
- 15. Bello A, Jarvis RH. A review of esthetic alternatives for the restoration of anterior teeth. J Prosthet Dent. 1997; 78(5):437-40.

- Judd PL, Casas MJ. Psychosocial perceptions of premature tooth loss in children. Ont Dent. 1995; 72(8):16-8, 20, 22-3.
- 17. Koroluk LD, Riekman GA. Parental perceptions of the effects of maxillary incisor extractions in children with nursing caries. ASDC J Dent Child. 1991; 58(3):233-6.
- 18. Izgi AD, Kale E, Nigiz R. Esthetic rehabilitation of anterior teeth affected by enamel hypoplasia: two case reports. Turkiye Klinikleri J Dental Sci 2006; 12:99-103.
- Andrews P, Levine N, Milnes A, Pulver F, Sigal M, Titley K. Advances in the treatment of acquired and developmental defects of hard dental tissues. Curr Opin Dent. 1992; 2:66-71.
- 20. Soares CJ, Fonseca RB, Martins LR, Giannini M. Esthetic rehabilitation of anterior teeth affected by enamel hypoplasia: a case report. J Esthet Restor Dent. 2002; 14(6):340-8.
- 21. Dietschi D. Optimising aesthetics and facilitating clinical application of free-hand bonding using the 'natural layering concept'. Br Dent J. 2008;204:181-5.
- 22. Izgi AD, Ayna E. Direct restorative treatment of peg-shaped maxillary lateral incisors with resin composite: a clinical report. J Prosthet Dent. 2005; 93(6):526-9.
- 23. Belli S, Tanriverdi FF, Belli E. Colour stability of three esthetic laminate materials against to [sic] different staining agents. J Marmara Univ Dent Fac. 1997; 2(4):643-8.
- 24. Stappert CF, Ozden U, Gerds T, Strub JR. Longevity and failure load of ceramic veneers with different preparation designs after exposure to masticatory simulation. J Prosthet Dent. 2005; 94(2):132-9.
- 25. Bekes K, Boeckler L, Gernhardt CR, Schaller HG. Clinical performance of a self-etching and a total-etch adhesive system–2-year results. J Oral Rehabil. 2007; 34(11):855-61.
- 26. Erickson RL, De Gee AJ, Feilzer AJ. Fatigue testing of enamel bonds with self-etch and total-etch adhesive systems. Dent Mater. 2006; 22(11):981-7.
- 27. Strydom C. Self-etching adhesives: review of adhesion to tooth structure part I. SADJ. 2004; 59(10):413, 415-7, 419.
- 28. Franco EB, Francischone CE, Medina-Valdivia JR, Baseggio W. Reproducing the natural aspects of dental tissues with resin composites in proximoincisal restorations. Quintessence Int. 2007; 38(5):505-10.

About the Authors

Yahya Orcun Zorba, MS, PhD (Corresponding Author)

Dr. Zorba is an assistant professor in the Department of Restorative Dentistry of Erciyes University Dentistry Faculty in Kayseri, Turkey. His special interests include biomechamical properties of restorative materials and esthetic rehabilitation of teeth.

e-mail: orcunzorba@yahoo.com

Yusuf Ziya Bayindir, MS, PhD



Dr. Bayindir is an associate professor in Operative Dentistry of Ataturk University Faculty of Dentistry in Erzurum, Turkey. His research interests include restorative materials, dental bonding systems, and different post and

core materials in restorative dentistry.

e-mail: yzbayy@hotmail.com

Cagatay Barutcugil, MS



Dr. Barutcugil is a research assistant in Operative Dentistry of Ataturk University Faculty of Dentistry in Erzurum, Turkey. His research interest includes biomechanical characteristics of

restorative dentistry and post and core materials.

e-mail: c.barutcugil@hotmail.com