10.5005/jp-journals-10024-2138

CLINICAL TECHNIQUE



Shaping of the Root Canal System: A Multistep Technique

Livio Gallottini

ABSTRACT

Aim: The aim of this scientific work is to illustrate the technique of shaping the root canal system using the multistep technique.

Background: Over time, various endodontic instrumentation techniques have been put forward, from the "step-back" technique (apical–coronal) to the "crown-down" technique (coronal–apical), the "double-flared" technique, and the most recent "single-length" technique.

Technique: The multistep technique involves six steps, one of the main objectives of these being the safety of the use of mechanical instruments with a reduction in the risk that they fracture. This technique ("mixed") provides for the use of both manual instruments in stainless steel and mechanical instruments in nickel titanium (Ni-Ti).

Conclusion: The multistep technique is based on a standardized, flexible, and clinical protocol, which can provide for a reduction in the number of endodontic passages and instruments used and, therefore, a simplification of the operating procedure depending on both the difficulty of the root canals and the competence of the operator.

Clinical significance: This technique is a technique for shaping the endodontic space that allows the set objectives of endodontic therapy to be reached in a predictable way with a reduced risk of iatrogenic complications.

Keywords: Clinical technique, Endodontic, Files, Instruments, Nickel, Preparation, Reciprocating, Root canal, Rotary, Shaping, Titanium.

How to cite this article: Gallottini L. Shaping of the Root Canal System: A Multistep Technique. J Contemp Dent Pract 2017;18(9):851-855.

Source of support: Nil

Conflict of interest: None

Department of Medicine and Surgery, Piazzale Filippo il Macedone, Rome, Italy

Corresponding Author: Livio Gallottini, Department of Medicine and Surgery, Piazzale Filippo il Macedone, Rome Italy, Phone: +393355469409, e-mail: livio.gallottini@gmail.com

BACKGROUND

Treatment of the root canal system involves endodontic preparation and filling.

The endodontic anatomy has not changed, in the same way that the mechanical and biological objectives of canal shaping formulated more than 40 years ago by Schilder in 1974¹ have not changed. What has instead profoundly changed over time is the technology that makes available materials, devices, and techniques that make endodontic therapy more effective, efficient, quick, and predictable.

Endodontic instrumentation has experienced continuous development since the mid-1990s with the advent of the nickel titanium alloy. A myriad of endodontic instruments has been proposed over time, and the endodontic community has become a true Tower of Babel.

TECHNIQUE

Many years of clinical and didactic experience have made it possible to develop a rational, standardized yet flexible and clinical canal shaping protocol, which makes it possible to carry out an effective and above all safe endodontic preparation, step-by-step, using any type of endodontic instrument.

The protocol calls for a mixed technique and may also encompass a hybrid technique.

The mixed technique consists of the use of endodontic instruments both in stainless steel and nickel titanium, and both manual and mechanical types (rotating, reciprocating, or mixed).

The hybrid technique, on the contrary, consists of endodontic instruments from different manufacturers, which can be integrated with each other.

There are six shaping protocol steps (Table 1).

The first step involves scouting, with the use of International Organization for Standardization (ISO) manual stainless steel instruments with small tip diameters (0.08, 0.10, and 0.15) and standard taper (0.02). These

Table 1: Steps of the root canal shaping				
Preflaring	Glide-path management	Shaping	Gauging	Finishing
Mechanical	Mechanical	Mechanical	Manual	Mechanical
Rotary	Rotary	Rotary or reciprocating or mixed	Manual	Rotary
NiTi	NiTi	NiTi	NiTi	NiTi
Single file	Multi- or single file	Multi- or single file		
Coronal third	Working length	Working length		Working length
		0.25/0.06		0.30 upward
	Mechanical Rotary NiTi Single file	PreflaringGlide-path managementMechanicalMechanicalRotaryRotaryNiTiNiTiSingle fileMulti- or single file	PreflaringGlide-path managementShapingMechanicalMechanicalMechanicalRotaryRotaryRotary or reciprocating or mixedNiTiNiTiNiTiSingle fileMulti- or single fileMulti- or single fileCoronal thirdWorking lengthWorking length	PreflaringGlide-path managementShapingGaugingMechanicalMechanicalMechanicalManualRotaryRotaryRotary or reciprocating or mixedManualNiTiNiTiNiTiNiTiSingle fileMulti- or single fileMulti- or single fileVorking lengthCoronal thirdWorking lengthWorking length

NiTi: Nickel titanium

tools should be used precurved with a watch-winding motion and must reach the presumed working length. The 0.15/0.02 file is used to determine the initial electronic or radiographic working length and will be used as a patency file in the other steps of the protocol. This step serves to become acquainted with the endodontic system.

The second step involves the preflaring or early coronal preenlargement of the coronal third of the root canal, using "dedicated" nickel titanium rotary instruments (in clockwise continuous rotation), which have the following characteristics: larger tip diameter (from 0.25 to 0.35), larger taper (from 0.08 to 0.12), and shorter instrument length and working part. These tools are used exclusively in the first coronal 3 to 4 mm of the root canal. The goal of this step is to eliminate the dentinal triangle and canal interferences and conditioning, to allow direct rectilinear access first to the apical third before the canal curve. These instruments should be used selectively on the external wall in the molars to avoid the risk of lateral perforations (stripping) at the internal wall level (furca).

The third step involves glide path development, using "dedicated" nickel titanium rotary instruments (in clockwise continuous rotation), which have the following characteristics: smaller tip diameter (from 0.10 to 0.20) and moderate taper (from 0.03 to 0.05). These instruments must reach the established working length. They can provide for a multifile sequence with two or three instruments, or a single-file sequence with only one instrument. These instruments are the first rotary tools to reach the working length and serve to secure the subsequent mechanical tools.

The first three steps of the protocol are propaedeutic to the next step and ensure greater safety in canal preparation with mechanical instruments and a lower risk of fracture of endodontic instruments within the root canal.

The fourth step involves the actual shaping of the root canal, using a rotary (in clockwise continuous rotation), reciprocating, or mixed motion (clockwise continuous rotation/reciprocating) instruments, which have different characteristics depending on the various manufacturers. These instruments must reach the established working length. They can provide for a multifile sequence with multiple tools or a single-file sequence with only one instrument. Usually, multifile sequence tools are multiuse,

while single-file sequence tools are recommended single use (without clarifying, however, whether they are to be considered mono-canal, mono-dental, or mono-patient). The purpose of this step is to mold a minimum predetermined shape into the working length with a tip diameter of 0.25 and a taper of 0.06. These minimum predetermined sizes enable the most advanced techniques of root canal filling with warm gutta-percha to be utilized effectively thereafter.

The fifth step involves gauging using ISO manual nickel titanium instruments, with tip diameters from 0.25 upward (0.30, 0.35, 0.40, etc.) and standard taper (0.02). The purpose of this step is to empirically verify the diameter of apical preparation, which may be larger than 0.25, namely, the amount achieved in the shaping step.

The sixth step involves finishing the apical third using rotary nickel titanium instruments (in clockwise continuous rotation), which have the following characteristics: tip diameters >0.25 and moderate taper (from 0.06 to 0.02). One rule to keep in mind is that when the tip diameter increases, the taper should not increase as a result, as it would increase the rigidity of the instrument even though made from nickel titanium - with the risk of apical transportation. These tools must reach the working length. The purpose of this step is to finish the apical third by performing a more accurate mechanical cleansing of the main apical foramen, but above all by connecting the apical preparation diameter with the minimum predetermined taper molded at the end of the shaping step, creating a shape of retention and resistance in the last apical 5 mm to reduce the risk of root canal overfilling.

This shaping technique is, therefore, defined as a multistep technique as it involves several steps that follow one after the other to ensure greater safety in the use of mechanical instruments while at the same time achieving the objective of the adequate shaping of the root canal.

The problem of shaping was, therefore, "worked out" so that efficiency could be improved in the use of dedicated endodontic instruments with a specific function in the different parts of the root canal and during the various steps of endodontic work.

"One-file" techniques, although often advertised on the market, do not exist; therefore, as in this case

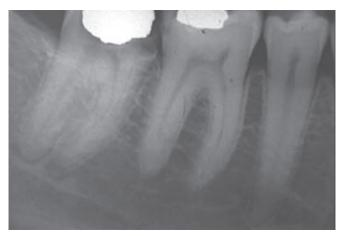

Fig. 1: Preoperative X-ray: Right second lower molar with secondary caries and pulpitis

reference is made to the use of a single-file instrument in the shaping step, but to complete the canal shaping more than one endodontic instrument is necessary. Scouting with manual stainless steel instruments is an indispensable initial step of canal preparation, which facilitates familiarity with the root canal and establishes the working length (Figs 1 and 2). Preflaring with dedicated rotary nickel titanium instruments quickly eliminates all interferences in the coronal third of the root canal, allowing rectilinear access for subsequent mechanical instruments. Dedicated rotary nickel titanium instruments for glidepath management are the first mechanical instruments to reach the full working length, creating a safe path for the mechanical instruments used for the actual shaping. In this way, the shaping step is safer and can be performed with a multifile or single-file sequence and in any case with a single-length technique. At this point, the apical preparation diameter may be verified and finally, if necessary, apical finishing performed, which provide adequate groove filling (Fig. 3).

DISCUSSION

Schilder was the first endodontist to encode a protocol both for root canal shaping with manual stainless steel instruments with the "step-back" technique,¹ and filling.²

Other techniques were also subsequently introduced including "step-down" and crown-down.^{3,4}

The step-back technique involves an apical–coronal approach, with instruments from the smallest to the largest diameter, all brought to the established working length. After having reached the apical preparation diameter considered suitable, instruments of increasingly large diameter are used, but at an increasingly short working length, creating taper.

The crown-down technique, on the contrary, involves a coronal–apical approach with instruments with the largest to the smallest diameter, brought as far as Shaping of the Root Canal System: A Multistep Technique

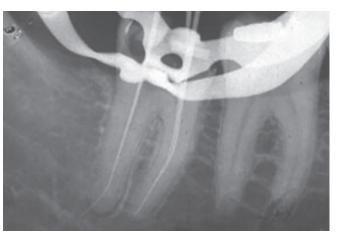

Fig. 2: Intraoperative X-ray: Radiographic working length determination

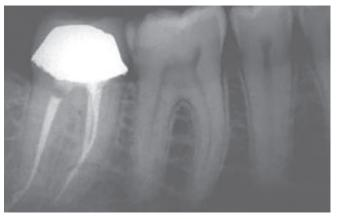

Fig. 3: Postoperative X-ray: Root canal treatment and a full porcelain-fused-to-metal crown

the canal allows, without therefore wishing to reach the set working length immediately. The working length is reached progressively, and the apical preparation diameter is established.

Over time, a hybrid approach was proposed with the "double-flared" technique, in which both abovementioned techniques were integrated.⁵

In Italy, Riitano⁶ introduced the "three-step" technique, which also included the use of mechanical stainless steel instruments (RISPI, Micro-Mega, Besancon, France), and above all studied canal instrumentation in-depth in relation to endodontic anatomy.⁷⁻¹¹

Ruddle¹²⁻¹⁵ proposed various concepts and different strategies in approaching endodontic shaping.

Malagnino et al¹⁶⁻¹⁸ explored shaping techniques with rotary nickel titanium instruments and in 2011 presented the "simultaneous" technique which, through a crown-down approach, involved the use of every rotary nickel titanium instrument up to the full working length ("single-length" technique).

Gallottini¹⁹⁻²¹ emphasized the effectiveness of mixed shaping techniques and mechanical nickel titanium

Livio Gallottini

instruments in the endodontic treatment of curved canals and in complex cases.

Ruddle²² highlighted the importance of the endodontic access cavity in the use of mechanical nickel titanium instruments. Mounce²³ reported the effectiveness of manual scouting with hand stainless steel instruments also with techniques using mechanical nickel titanium instruments, and Ruddle et al²⁴ illustrated the various options in managing the glide-path step.

Ruddle and Machtou^{25,26} emphasized the role of the new geometries of mechanical nickel titanium instruments. The effectiveness of the reciprocating movement and reciprocating single-file nickel titanium files in endodontic shaping has also been demonstrated.^{27,28} Riitano et al²⁹ and Ruddle³⁰ highlighted the importance of the apical third finishing.

CONCLUSION

In recent years, endodontics was characterized by continuous technological development,³¹ which, however, apparently changed the rules of the game, because both endodontic anatomy and the objectives for reaching endodontic success are the same as always. Technology has undoubtedly affected the efficacy and efficiency of endodontic therapy, reducing operating times and improving the predictability of treatments carried out by general dentists. However, the axioms of endodontic shaping remain unchanged and are still valid today.³²

To become disentangled from this wide-ranging commodity-related offering, it is necessary to be clear about a well-defined clinical protocol, which through knowledge, skills development, and experience can be flexible, but nevertheless fundamental for the purpose of reducing the risks of endodontic failure.

The use of a protocol may also allow the use of endodontic instruments from different manufacturers, potentially developing a hybrid technique with the aim of improving endodontic performance regardless of recommendations by dental companies.

In fact, it is often preferable, and even a guarantee of better results, to integrate different systems of endodontic instrumentation, rather than using only one system in a hard-line way.

Our protocol provides for six steps, but depending on the difficulties of the clinical case, with the proper experience, the steps may eventually be reduced, even skipping some steps that may be superfluous, therefore shortening operating times.

Simplification can sometimes lead to fewer mistakes because there are fewer steps to be taken, but excessive simplification with nonexpert operators or in difficult clinical cases can produce negative effects.

For these reasons, a multistep technique is advised.

CLINICAL SIGNIFICANCE

The multistep technique is a root canal instrumentation technique, which is based on standardized, but flexible, clinical protocol, which is found to be effective, safe, and predictable.

REFERENCES

- Schilder H. Cleaning and shaping the root canal. Dent Clin North Am 1974 Apr;18(2):269-296.
- Schilder H. Filling root canals in three dimensions. Dent Clin North Am 1967 Nov;723-744.
- Goerig AC, Michelich RJ, Schultz HH. Instrumentation of root canals in molar using the step-down technique. J Endod 1982 Dec;8(12):550-554.
- 4. Morgan LF, Montgomery S. An evaluation of the crown-down pressureless technique. J Endod 1984 Oct;10(10):491-498.
- 5. Fava LR. The double-flared technique: an alternative for biomechanical preparation. J Endod 1983 Feb;9(2):76-80.
- 6. Riitano F. The 3-stage method. Dent Cadmos 1976 Apr;44(4):10-20.
- Riitano F. Fundamental concepts and instruments in endodontics. Mondo Odontostomatol 1976 Jan-Feb;18(1):28-43.
- Riitano F. Root anatomy and endodontic instrumentation. Riv Ital Stomatol 1981;50(9):689-701.
- 9. Riitano F. Mechanical and chemical evacuation of the root canal. Riv Ital Stomatol 1982;51(5):447-452.
- Riitano F. Root canal preparation: operative technics and instrumentation. Minerva Stomatol 1986 May;35(5):534-545.
- Riitano F. Anatomic Endodontic Technology (AET) a crown-down root canal preparation technique: basic concepts, operative procedure and instruments. Int Endod J 2005 Aug;38(8):575-587.
- Ruddle C. Endodontic canal preparation: breakthrough cleaning and shaping strategies. Dent Today 1994 Feb;13(2):44, 46, 48-49.
- Ruddle CJ. Root canal therapy: rationale for treatment. J Calif Dent Assoc 1997 Nov;25(11):766-767.
- 14. Ruddle CJ. Current concepts for preparing the root canal system. Dent Today 2001 Feb;20(2):76-83.
- 15. Ruddle CJ. Nickel-titanium rotary instruments: current concepts for preparing the root canal system. Aust Endod J 2003 Aug;29(2):87-98.
- Malagnino V, Gallottini L, Passariello P. Some unusual clinical cases on root anatomy of permanent maxillary molars. J Endod 1997 Feb;23(2):127-128.
- Malagnino VA, Gatto R. Today's trends in endodontics. Minerva Stomatol 2003 Feb;52(1-2):57-63.
- Malagnino VA, Rossi-Fedele G, Passariello P, Canullo L. "Simultaneous technique" and a hybrid Microseal/PacMac obturation. Dent Update 2011 Sep;38(7):477-478, 481-482, 484.
- Migliau G, Turco S, Guida A, Gallottini L. Treatment of curved canals: from stainless steel to nickel titanium. Minerva Stomatol 2004 Jun;53(6):325-335.
- Giovannone T, Migliau G, Bedini R, Ferrari M, Gallottini L. Shaping outcomes using two Ni-Ti rotary instruments in simulated canals. Minerva Stomatol 2008 Apr;57(4): 143-154.
- Migliau G, Pepla E, Besharat LK, Gallottini L. Resolution of endodontic issues linked to complex anatomy. Ann Stomatol (Roma) 2014 Mar;5(1):34-40.



Shaping of the Root Canal System: A Multistep Technique

- Ruddle CJ. Access preparation endodontic: an opening for success. Dent Today 2007 Feb;26(2):114, 116-119.
- 23. Mounce RE. Endodontic techniques for scouting the apical thirds of root canals. J Calif Dent Assoc 2006 Mar;34(3):209-212.
- 24. Ruddle CJ, Machtou P, West JD. Endodontic canal preparation: innovations in glide path management and shaping canals. Dent Today 2014 Jul;33(7):118-123.
- 25. Ruddle CJ. Nickel-titanium rotary systems: review of existing instruments and geometries. Dent Today 2000 Oct;19(10): 86-88, 90-95.
- Machtou P, Ruddle CJ. Advancements in the design of endodontic instruments for root canal preparation. Alpha Omegan 2004 Dec;97(4):8-15.

- 27. Ruddle CJ. Canal preparation: single-file shaping technique. Dent Today 2012 Jan;31(1):124, 126-129.
- Ruddle CJ, Machtou P, West JD. The shaping movement: fifthgeneration technology. Dent Today 2013 Apr;32(4):94, 96-99.
- 29. Riitano F, Garberoglio R, Riitano G. Anatomic-operative considerations with special reference to the apical third. Attual Dent 1988 Nov;4(38):23-24.
- 30. Ruddle CJ. Finishing the apical one third. Endodontic considerations. Dent Today 2002 May;21(5):66-70, 72-73.
- Ruddle CJ. Endodontic advancements: game-changing technologies. Dent Today 2009 Nov;28(11):82, 84.
- 32. Ruddle CJ. Shaping for success everything old is new again. Dent Today 2006 Apr;25(4):120, 122-127.